A Case of Rare Aniridia in a Patient who Underwent Intraocular Lens Exchange

A patient who underwent intraocular lens (IOL) exchange and did not report any trauma presented with total aniridia, or missing iris, and vitreous hemorrhage two months after the procedure

Aniridia

Vitreous hemorrhage

What are the possible explanations for uprooted and missing iris?

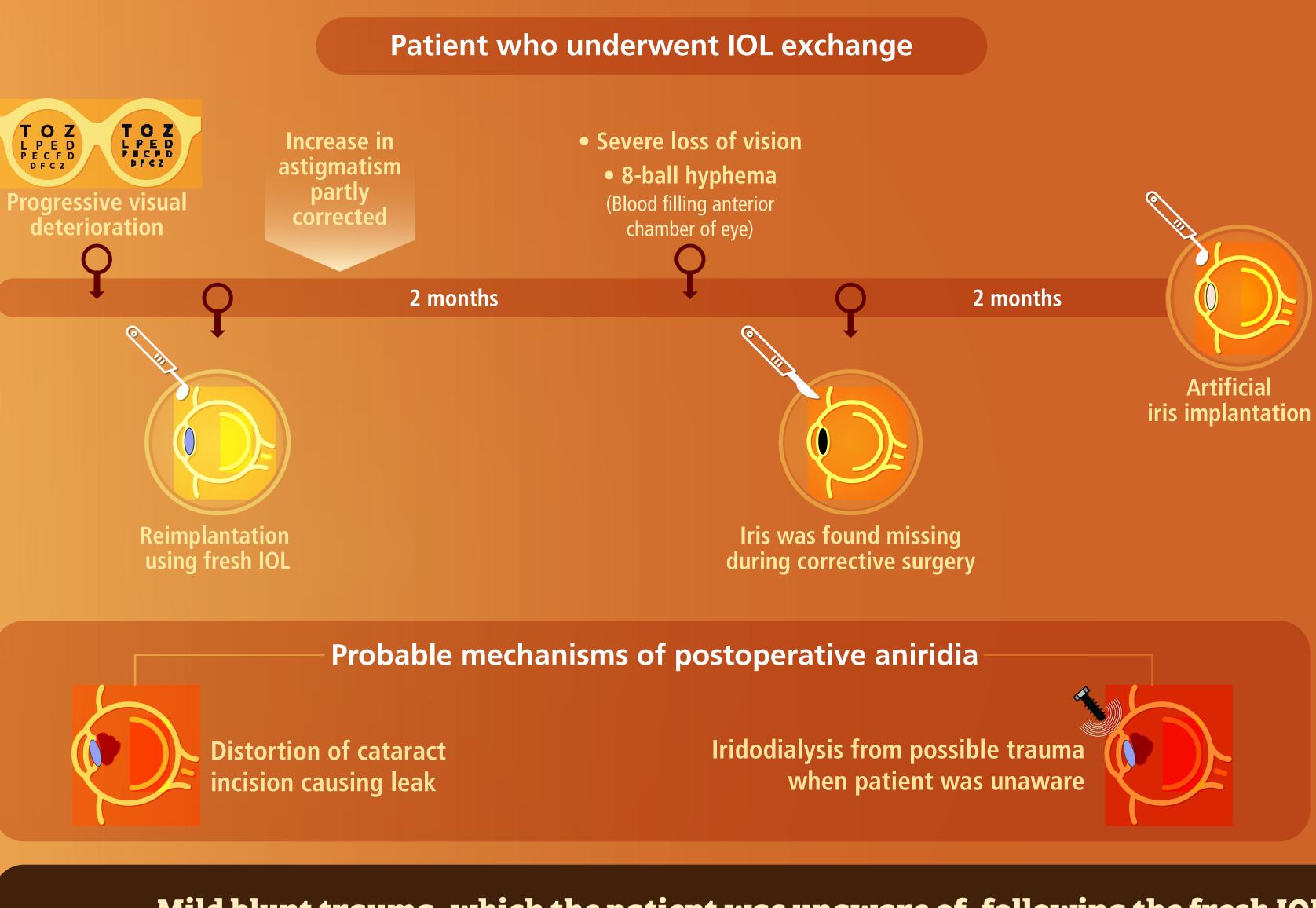

Mild blunt trauma, which the patient was unaware of, following the fresh IOL reimplantation surgery is most likely to be the cause of 8-ball hyphema and missing iris

The 8-ball surprise

Nenning *et al*. (2020) JCRS Online Case Reports | DOI: 10.1097/j.jcro.00000000000000000



